ABA:70928270

VMH

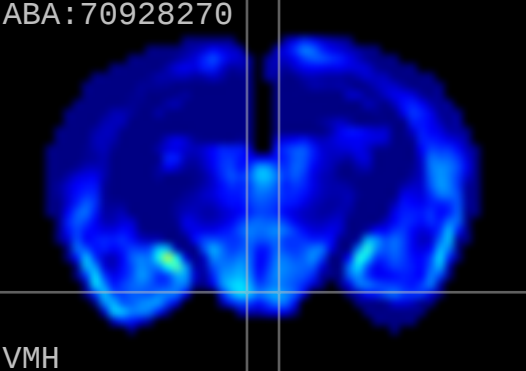

A coronal brain scan image, likely a PET or SPECT scan, showing a blue-colored brain against a black background. A white crosshair is centered on the brain. In the lower-left quadrant, there is a small, bright yellow-green spot, indicating a region of increased metabolic activity or a lesion. The text 'ABA:70928270' is in the top-left corner, and 'VMH' is in the bottom-left corner.