ABA:70928385

A anterior



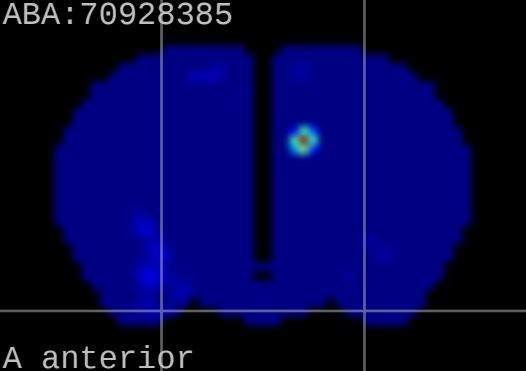

This is a PET scan image of a brain, likely a coronal section. The image shows a blue background with a central vertical black line representing the midline. A small, bright, circular area of increased activity is visible in the right hemisphere, near the top. The text 'ABA:70928385' is at the top left, and 'A anterior' is at the bottom left.