ABA:70946614

VMH



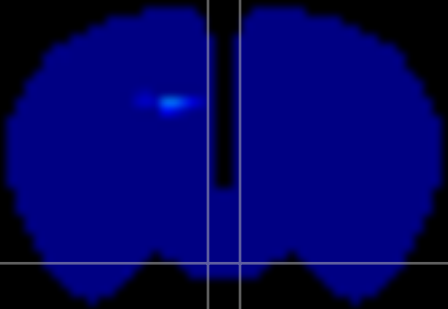

A brain scan image, likely a PET or SPECT scan, showing a cross-section of the brain. The image is predominantly blue, indicating low activity, with a small, bright yellow/orange spot in the center-left region, which is labeled 'VMH' (ventral medial hypothalamus). The image is overlaid with a white grid.