ABA:71023032

VMH

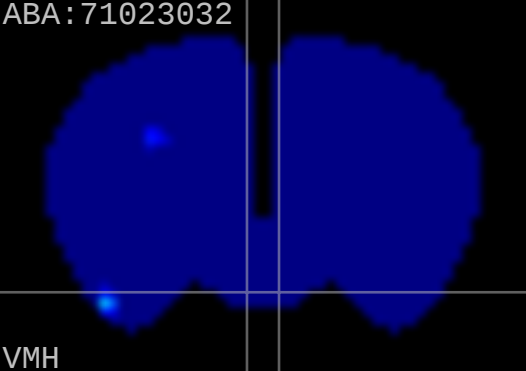

A coronal brain scan image, likely from a PET or SPECT study, showing a blue highlighted region in the left hemisphere. The image is divided into four quadrants by a vertical and a horizontal white line. The text "ABA:71023032" is in the top-left corner, and "VMH" is in the bottom-left corner. The blue region is located in the lower-left quadrant, near the bottom edge of the brain slice.