ABA:71064051

CPu medial

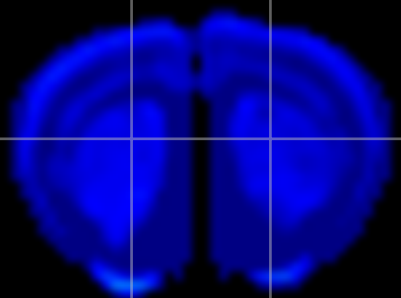

A coronal brain scan image showing a blue-colored region of activation in the medial corpus callosum. The image is overlaid with a white crosshair. The text 'ABA:71064051' is in the top left, and 'CPu medial' is in the bottom left.