ABA:71380893

S0



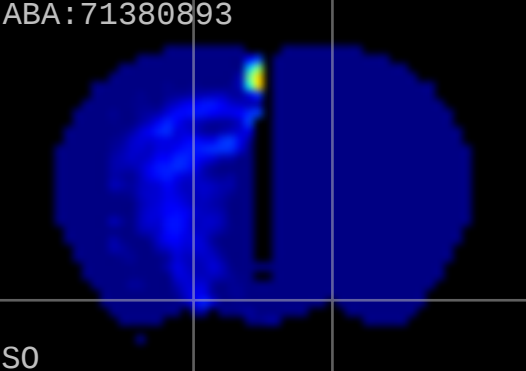

The image displays a brain scan, likely an MRI or PET scan, with a color scale ranging from blue (low intensity) to yellow/white (high intensity). A prominent, localized area of high intensity is visible in the upper central region, possibly indicating a lesion or a specific anatomical feature. The image is overlaid with a white grid, and the text 'ABA:71380893' is visible in the top left corner, and 'S0' is visible in the bottom left corner.