ABA: 71587899

Tg



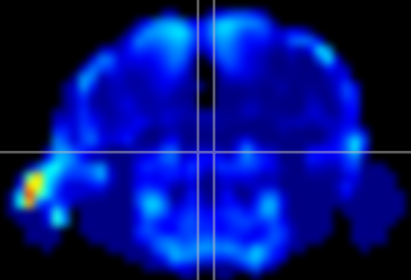

The image displays a brain scan, likely a PET or SPECT scan, with a color scale ranging from blue (low activity) to yellow/orange (high activity). A prominent, localized area of high activity is visible on the left side of the image, near the bottom. The rest of the brain area shown is predominantly blue, indicating lower activity levels. A white crosshair is overlaid on the image, dividing it into four quadrants.