ABA: 71668995

LH

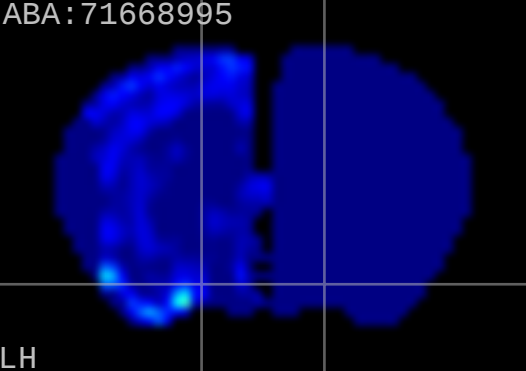

A coronal brain scan image, likely an MRI or PET scan, showing a cross-section of the brain. The image is predominantly black, with a bright blue highlighted region in the left hemisphere (viewer's left). A white crosshair is overlaid on the image, with a vertical line passing through the center and a horizontal line passing through the bottom. The text 'ABA: 71668995' is located in the top left corner, and 'LH' is located in the bottom left corner.