ABA:71670694

OB anterior

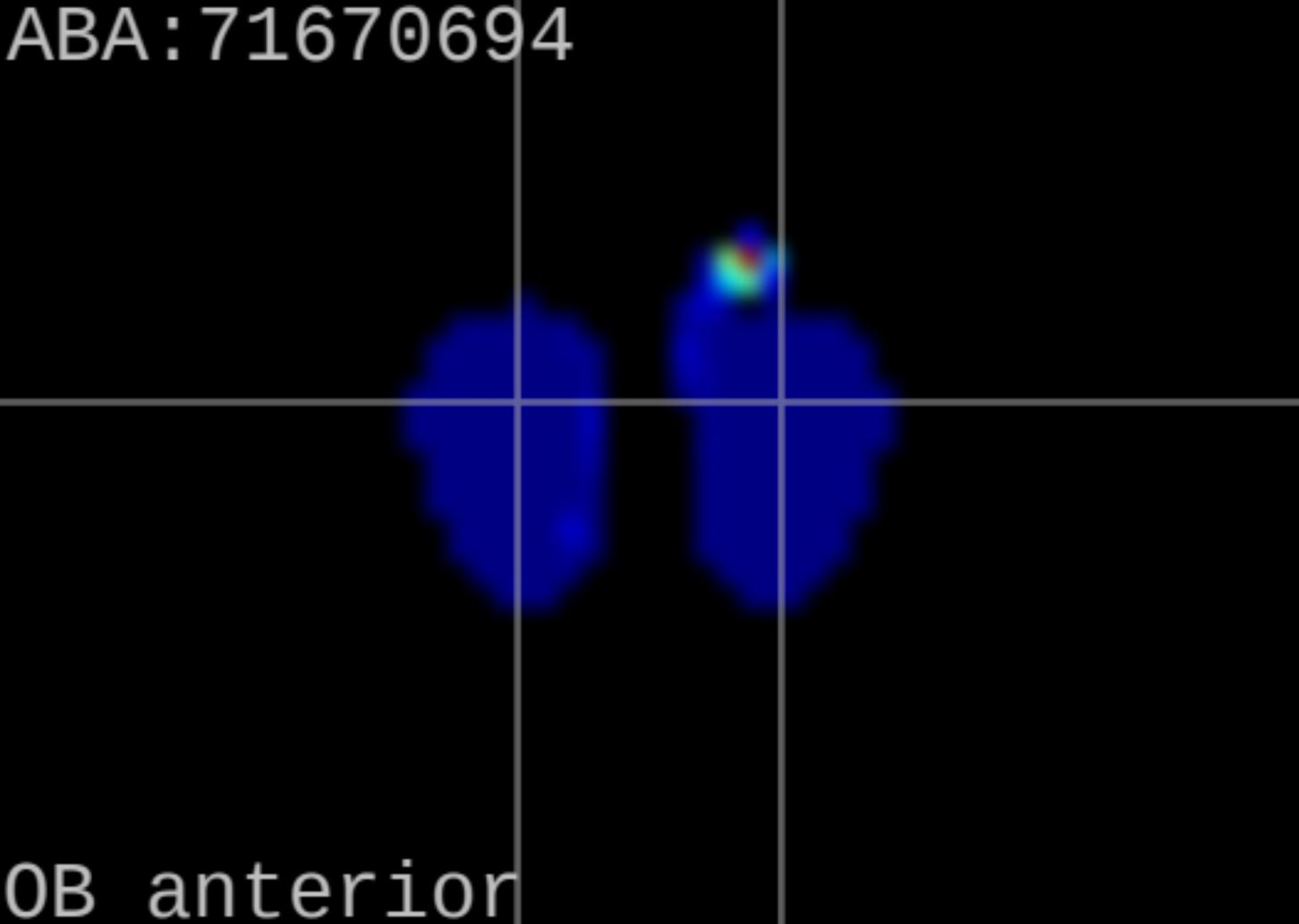

A brain scan image, likely a PET or SPECT scan, showing a localized area of high activity (red/yellow) in the right hemisphere, with the rest of the brain in blue. The image is overlaid with a white crosshair.