ABA:71764144

DM

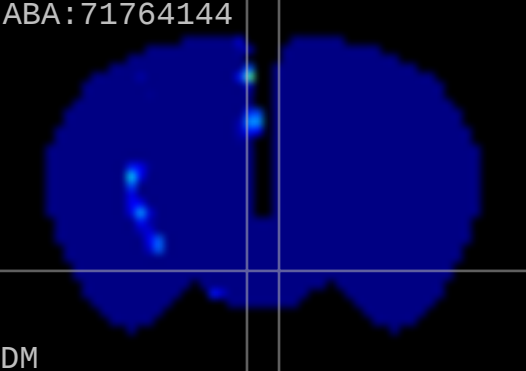

A brain scan image, likely a PET or SPECT scan, showing a cross-section of a brain. The image is predominantly blue, with a few small, bright spots indicating areas of increased activity. A vertical white line runs down the center of the image, and a horizontal white line runs across the middle. The text "ABA:71764144" is in the top left corner, and "DM" is in the bottom left corner.