ABA:71789855

SCN

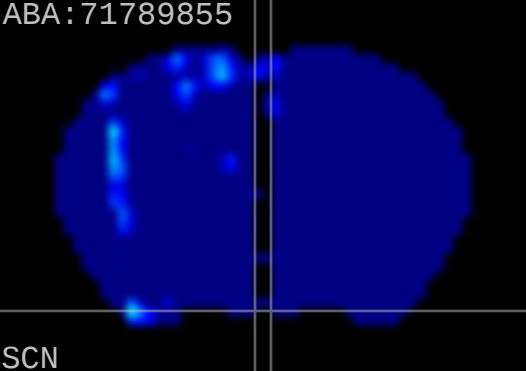

A brain scan image, likely a PET or SPECT scan, showing a coronal cross-section of a brain. The image is predominantly blue, with a vertical white line down the center and a horizontal white line across the middle. The text 'ABA:71789855' is in the top left and 'SCN' is in the bottom left. The brain structure is visible as a bright blue area against a black background.