ABA:71920509

A anterior

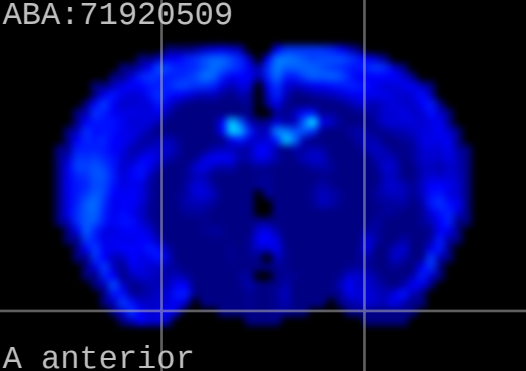

An axial brain scan image, likely a PET or SPECT scan, showing a cross-section of the brain. The image is predominantly blue, with a vertical white line indicating the midline. The text 'ABA:71920509' is in the top left, and 'A anterior' is in the bottom left.