ABA:73424038

VMH



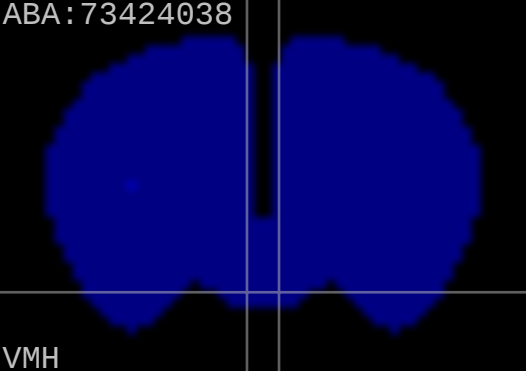

The image shows a coronal section of a rodent brain. A large, irregularly shaped area in the medial prefrontal cortex is highlighted in a solid blue color. This area is roughly symmetrical about the midline but slightly larger on the left side of the image. The rest of the brain tissue is shown in grayscale. A white crosshair is centered on the brain, with a vertical line passing through the midline and a horizontal line passing through the base of the brain.