ABA:73519705

VMH



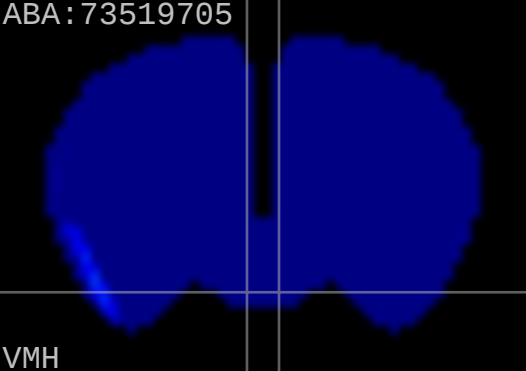

The image shows a coronal section of a brain, likely from a rodent, with a blue highlighted region in the left hemisphere. The brain is centered on a vertical white line, and a horizontal white line crosses it. The blue area is located in the lower-left quadrant, extending from the midline towards the left edge. The text 'ABA:73519705' is in the top-left corner, and 'VMH' is in the bottom-left corner.