ABA: 73520996

VPM/VPL



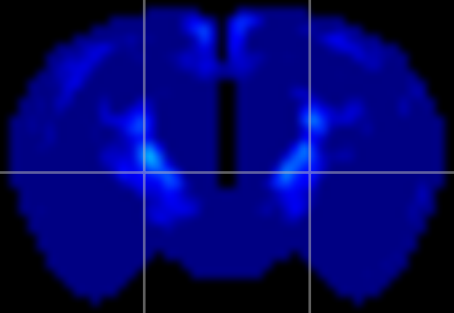

An axial brain scan image showing a blue-colored region of activation in the posterior parietal cortex, specifically in the VPM/VPL area. The image is overlaid with a white crosshair. The text 'ABA: 73520996' is in the top left, and 'VPM/VPL' is in the bottom left.