ABA: 73584783

S0



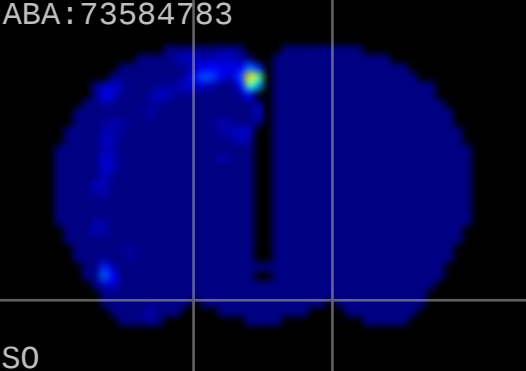

The image displays a brain scan, likely a PET or SPECT scan, showing a localized area of high activity (yellow/green) in the upper central region, surrounded by blue areas. The image is overlaid with a white grid.