ABA:73615782

OB posterior

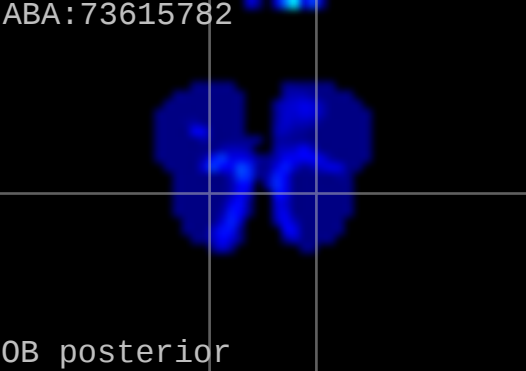

The image displays a brain scan with a white crosshair grid. A blue highlighted region is visible in the posterior area, centered around the intersection of the crosshairs. The text 'ABA:73615782' is located in the top left corner, and 'OB posterior' is in the bottom left corner.