ABA: 73992938

CPu medial



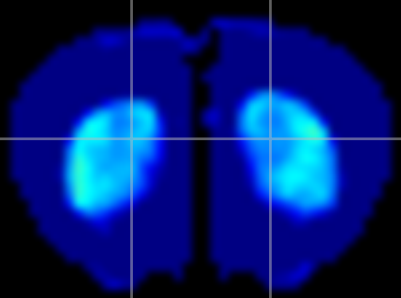

The image displays a medial view of a brain scan, likely a PET or SPECT scan, showing two prominent, bright blue regions of activity. These regions are symmetrically located on either side of the midline, representing the medial prefrontal cortex. The background is dark, and the image is overlaid with a white crosshair for orientation.