ABA:74273119

VPM/VPL

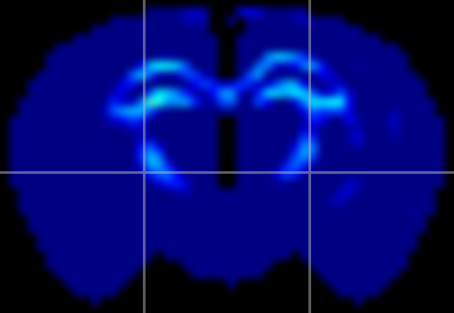

An axial brain scan image showing a cross-section of the brain. The image is predominantly blue, with a central region of higher intensity (lighter blue/cyan) indicating activation. This central region is roughly oval-shaped and centered on the midline. The image is overlaid with a white crosshair that divides the brain into four quadrants. The text 'ABA:74273119' is in the top left, and 'VPM/VPL' is in the bottom left.