ABA: 74357549

DM



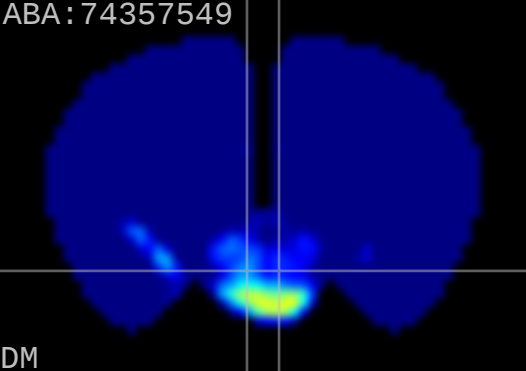

This is a brain scan image, likely a PET or SPECT scan, showing a localized area of high activity (yellow) in the central region, likely the brainstem or midline structures. The image is overlaid with a white crosshair. The text 'ABA: 74357549' is in the top left, and 'DM' is in the bottom left.