ABA:74511986

OB anterior

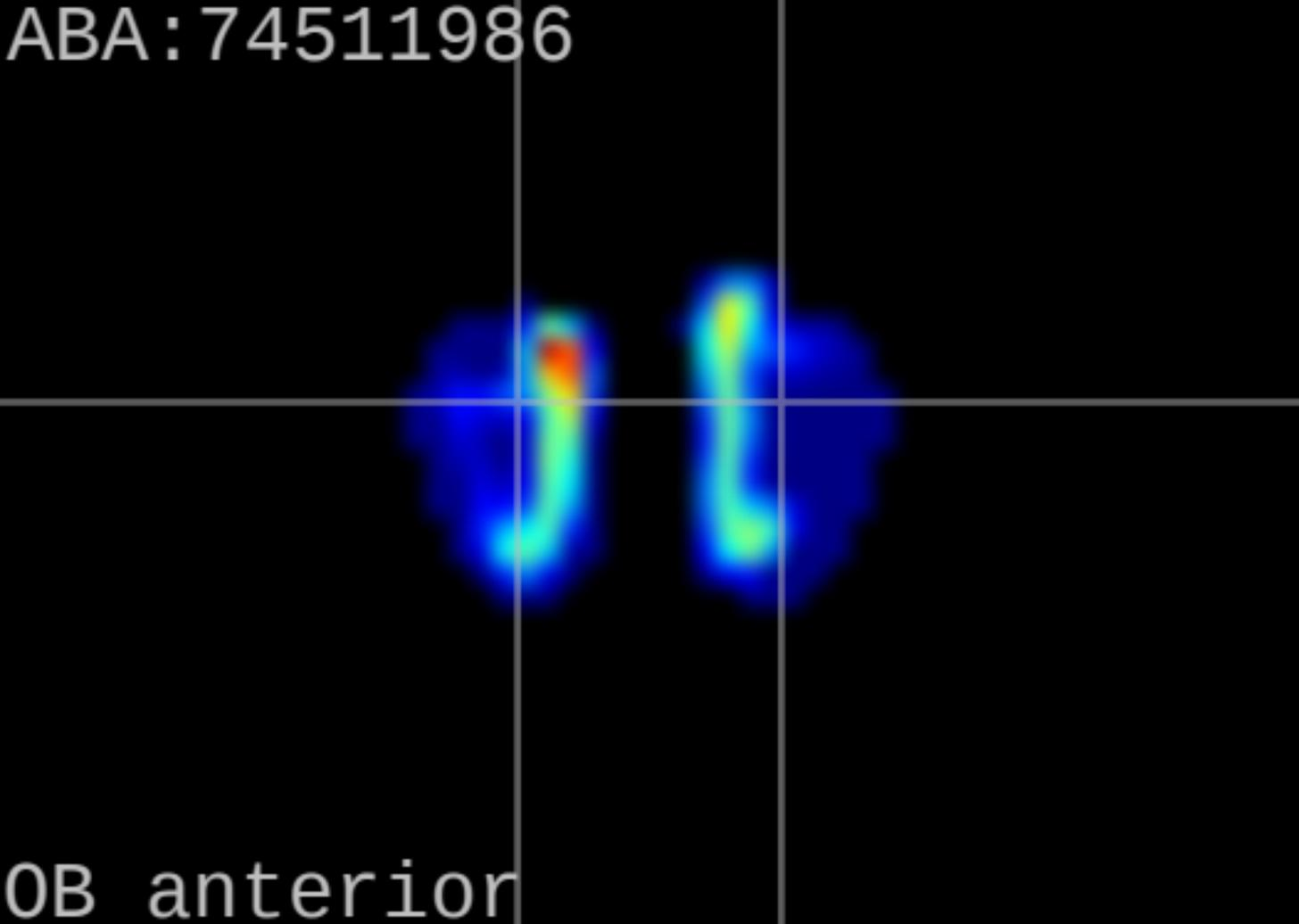

An axial PET scan of the brain. The image shows a cross-section of the brain with a color scale from blue (low activity) to red (high activity). A focal area of increased uptake is visible in the left hemisphere, indicated by a red and orange spot. The rest of the brain shows low-level activity represented by blue and cyan colors. A horizontal white line and a vertical white line intersect at the center of the brain.