ABA:74512027

MD

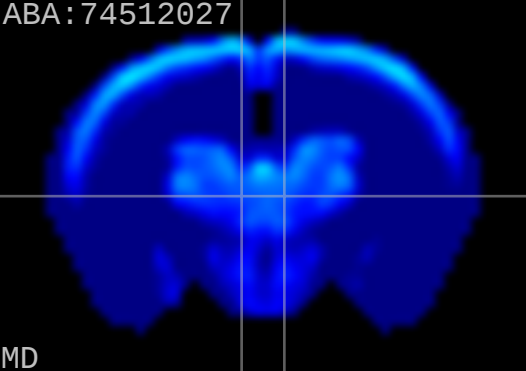

A coronal brain MRI scan showing a bright blue signal in the central region, likely indicating a lesion or abnormality. The image is overlaid with a white crosshair.