ABA:74581373

S0



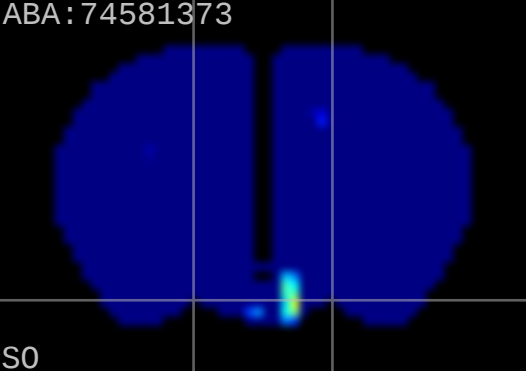

The image is a brain scan, possibly an MRI or PET scan, showing a cross-section of the brain. A grid is overlaid on the image. The text 'ABA:74581373' is in the top left, and 'S0' is in the bottom left. A bright, localized area of high intensity (yellow/red) is visible in the lower central region, indicating a lesion or abnormality. The rest of the brain tissue is shown in shades of blue.