ABA:74641307

VA/VL

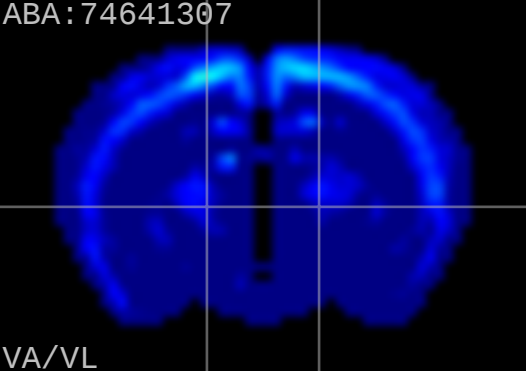

A coronal brain scan image, likely a PET or SPECT scan, showing a cross-section of the brain. The image is predominantly blue, with a central vertical structure (likely the brainstem or midline structures) appearing darker. The brain is surrounded by a white crosshair, which is centered on the image. The text 'ABA:74641307' is located in the top left corner, and 'VA/VL' is in the bottom left corner.