ABA:74724787

A posterior

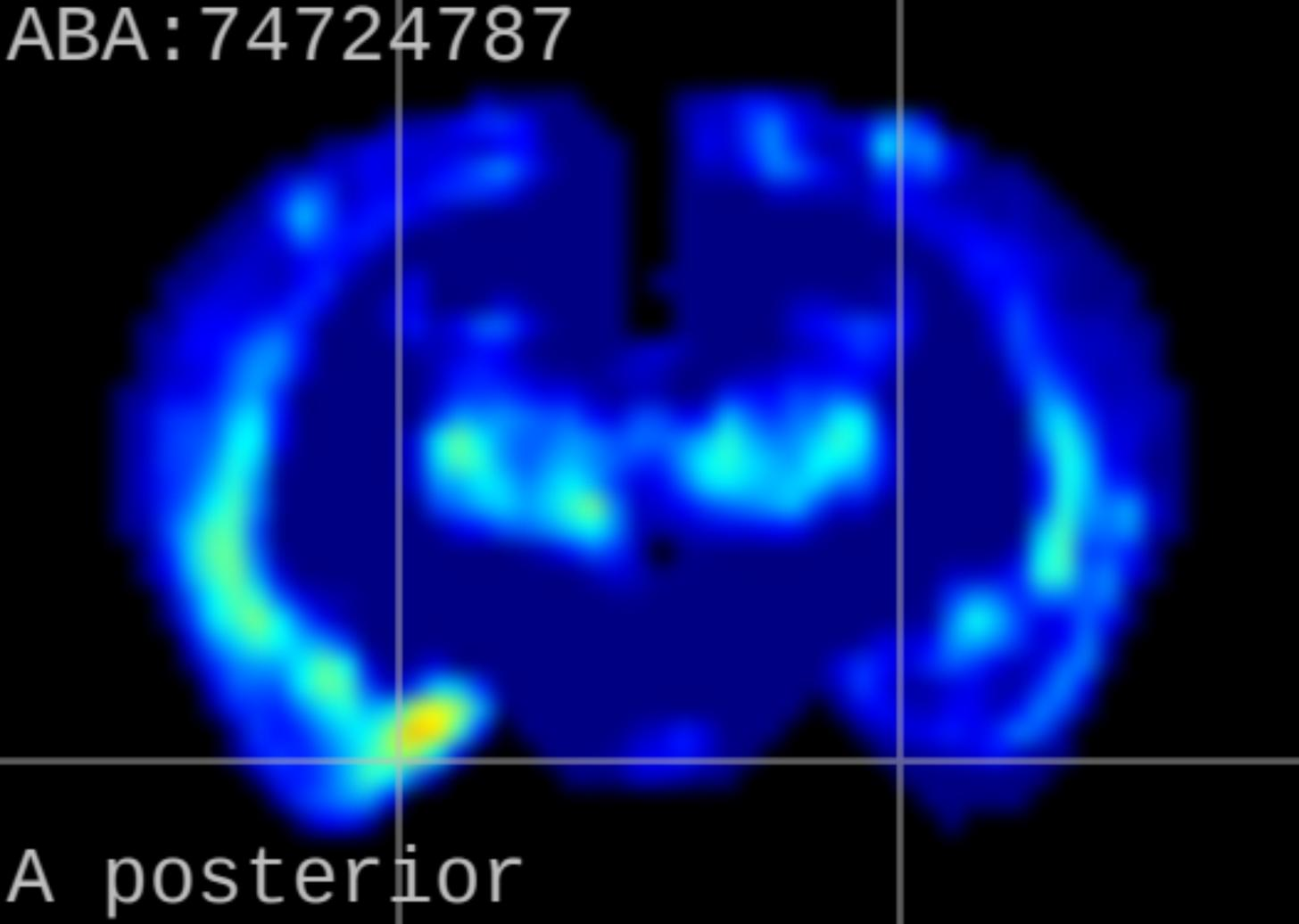

An axial brain scan image showing a focal area of high intensity (yellow) in the posterior region, likely the occipital lobe. The rest of the brain shows lower intensity (blue). The image is overlaid with a white grid. The text 'ABA:74724787' is in the top left, and 'A posterior' is in the bottom left.