ABA:74819329

A posterior

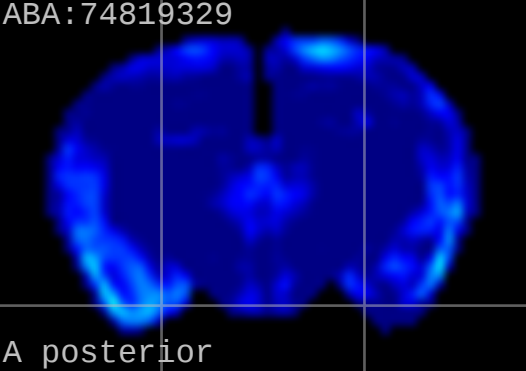

A posterior brain scan image, likely a PET or SPECT scan, showing a cross-section of the brain. The image is predominantly blue, with brighter blue and white highlights indicating areas of increased metabolic activity or tracer uptake. The brain's anatomical structures, including the cerebral cortex and central sulci, are visible. A white grid is overlaid on the image, with a vertical line and a horizontal line intersecting at the center.