ABA:74988343

DM

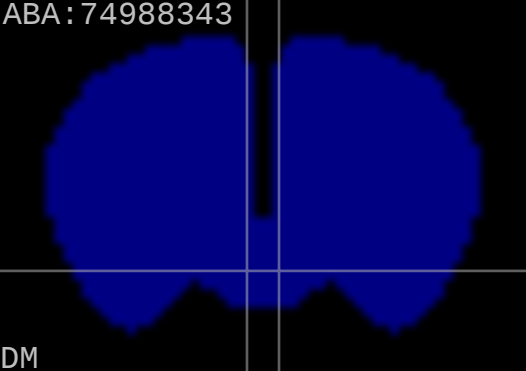

A blue brain scan image, likely a coronal section, showing the internal structure of a brain. The image is centered on a black background. A vertical white line and a horizontal white line intersect at the center of the brain, forming a crosshair. The brain tissue is represented by a solid blue color.