ABA: 74988460

M



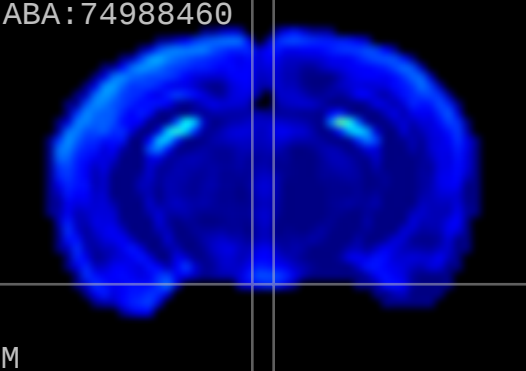

The image displays two coronal slices of a brain MRI. The left slice shows a focal area of hyperintensity (brighter) in the left hemisphere, which is more pronounced in the right slice. The brain tissue is shown in shades of blue and white against a black background. A vertical white line separates the two slices, and a horizontal white line is visible at the bottom.