ABA:75041528

DM

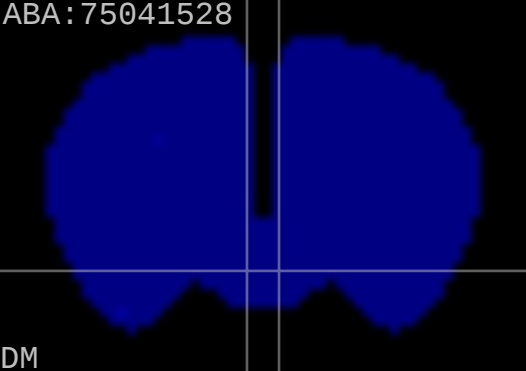

A blue brain scan image, likely a coronal section, showing the internal structure of a brain. A vertical white line runs through the center, and a horizontal white line runs across the middle. The image is labeled 'ABA:75041528' at the top and 'DM' at the bottom left.