ABA:75692954

A anterior

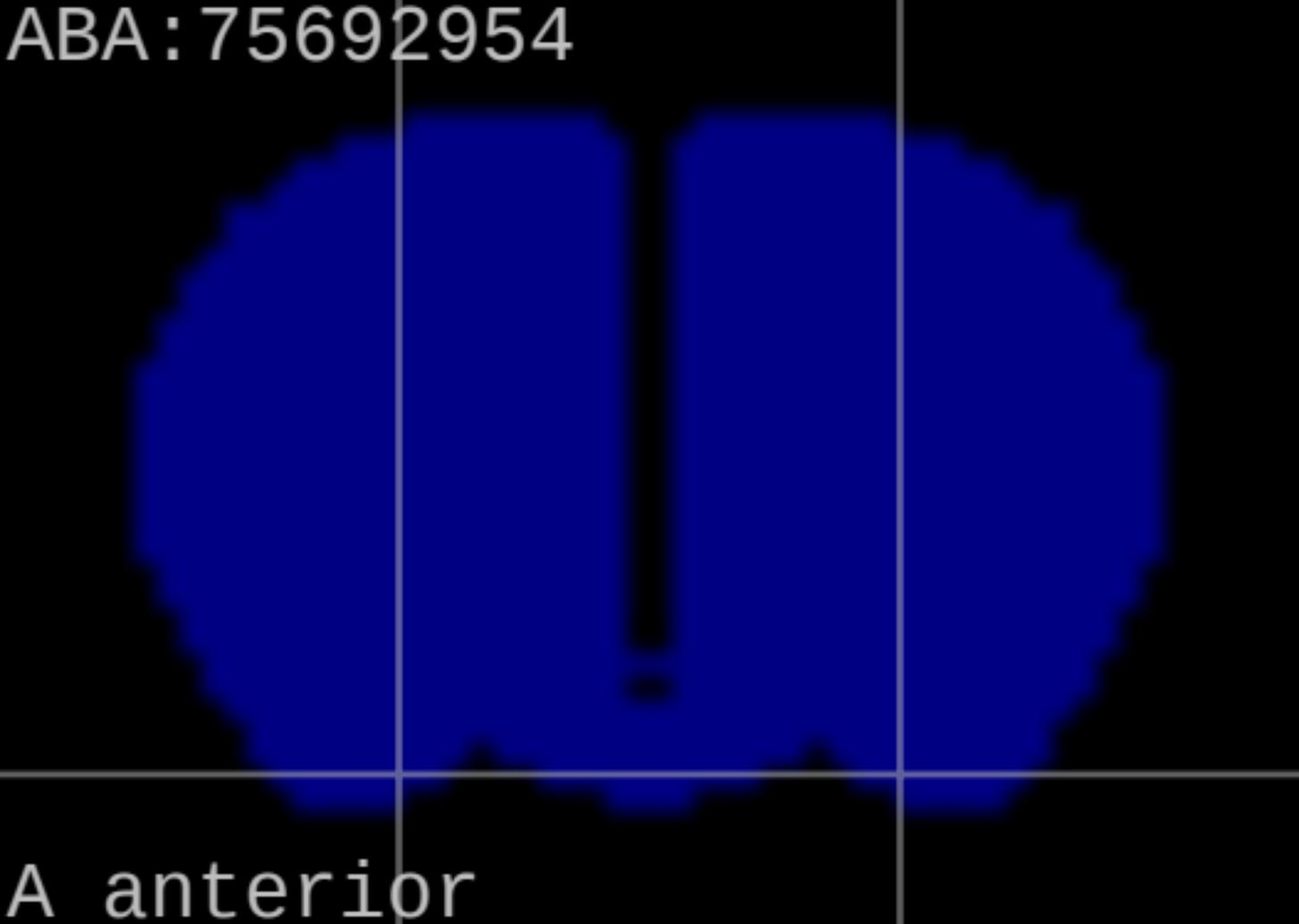

An axial brain scan slice with a blue highlighted region. The image is oriented with 'A anterior' at the bottom. The blue region is located in the posterior part of the brain, specifically in the occipital and parietal lobes, and is roughly U-shaped, following the midline and extending laterally. A vertical white line is positioned to the left of the blue region, and a horizontal white line is positioned below the blue region.