ABA:77340478

VMH

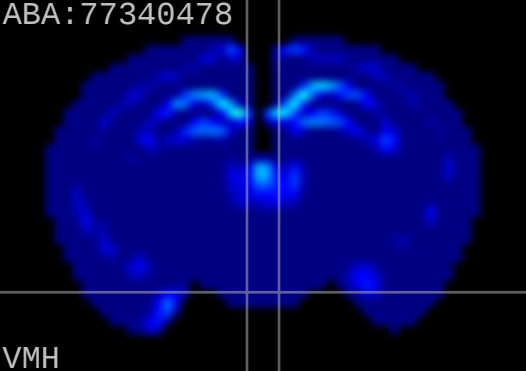

A coronal brain scan image, likely from a rodent, showing a blue-colored region of interest in the medial prefrontal cortex, labeled VMH. The image is overlaid with a white crosshair.