ABA:77414923

MD



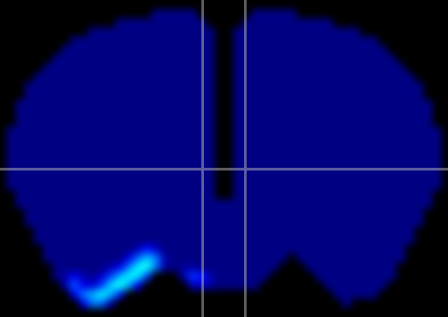

The image displays a cross-sectional view of a brain, likely from a magnetic resonance imaging (MRI) scan. The brain tissue is represented in shades of blue against a black background. A prominent, bright blue, elongated region is visible in the lower-left quadrant, indicating a specific area of interest or abnormality. The brain is divided into four quadrants by a vertical and a horizontal white line. The text 'ABA:77414923' is located in the top-left corner, and 'MD' is in the bottom-left corner.