ABA:77455006

A anterior

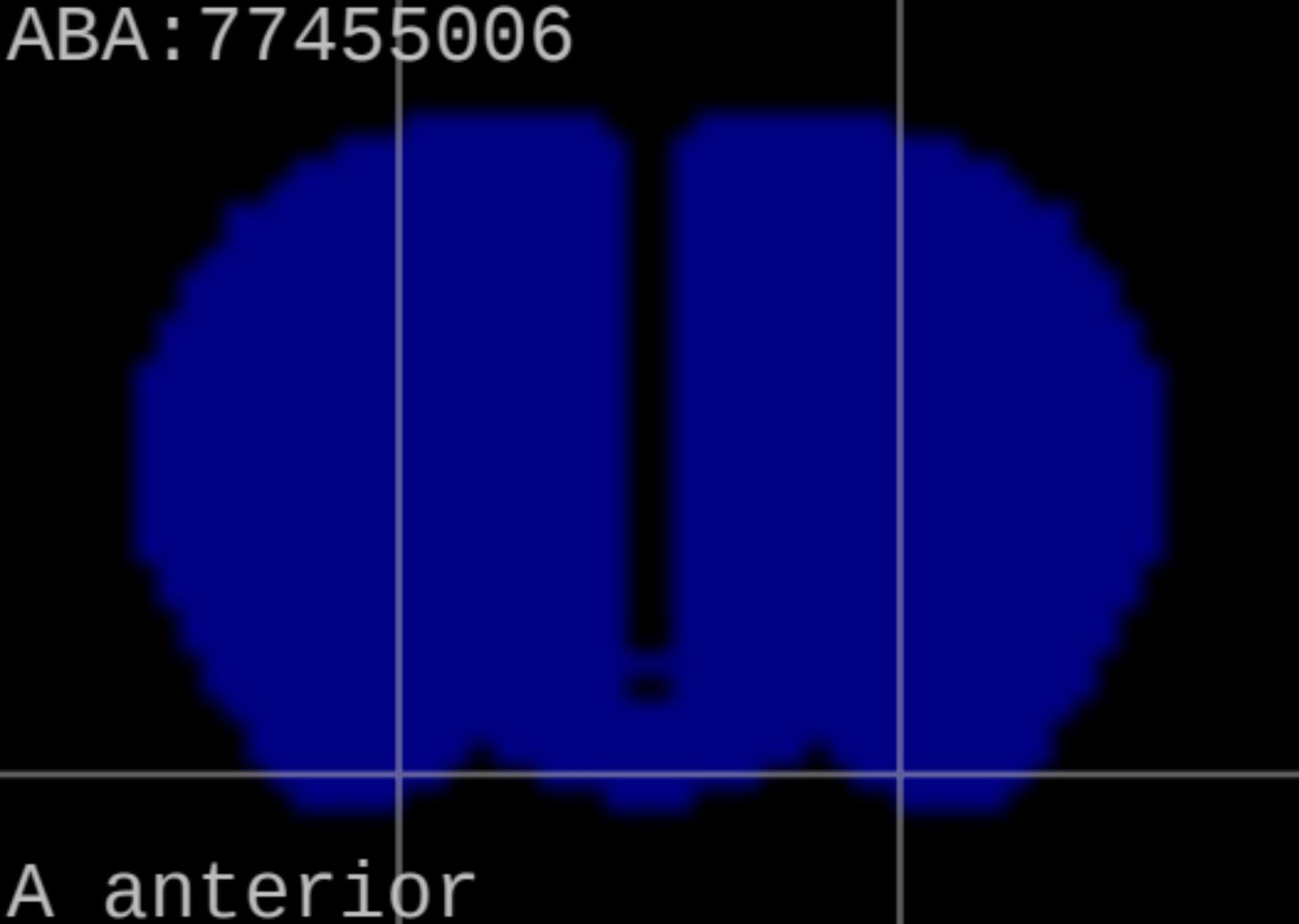

An axial MRI scan of a human brain. The image is predominantly black, representing the cerebrospinal fluid and other tissues. A bright red, U-shaped region is visible in the center, likely representing a specific anatomical structure or a region of interest. A vertical white line runs through the center of the brain, and a horizontal white line is positioned below the brain, intersecting the vertical line. The text 'ABA:77455006' is located at the top left, and 'A anterior' is at the bottom left.