ABA: 79591629

A anterior

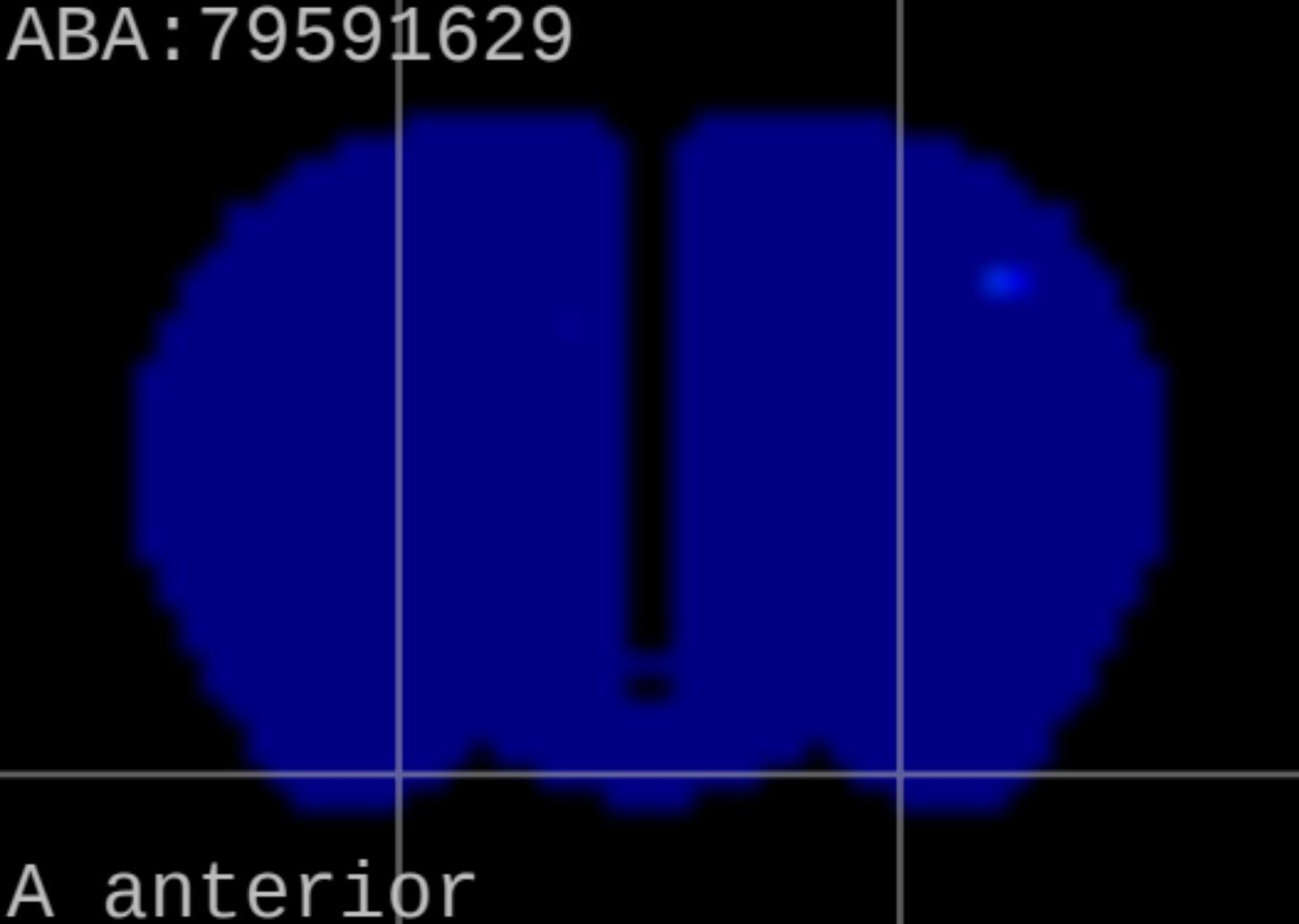

An axial brain scan showing a focal area of hyperintensity (red) in the right hemisphere, likely representing a lesion or abnormality. The image is overlaid with a white grid. The text 'ABA: 79591629' is at the top, and 'A anterior' is at the bottom left.